Objectives:

- Describe the derivatives of the midgut and hindgut organs
- Define the superior and inferior mesenteric arteries and demonstrate the blood supply of the midgut and hindgut organs
- Identify the different parts of the large intestine
- Describe the the venous drainage of the midgut and hindgut
- Describe the blood supply of the organs derived from foregut
- Describe the sympathetic and parasympathetic input to the prevertebral plexus and the route the fibers take to the viscera

Watch this dissection guide video:

View the interactive modules:

Identify checklist structures on the interactive photo and specimens in the virtual lab:

Viscera:

Small intestine

- Jejunum
- Ileum
- Ileocecal junction and valve
- Identify jejunum versus ileum

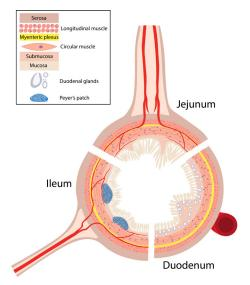

Schematic cross-section of small intestine

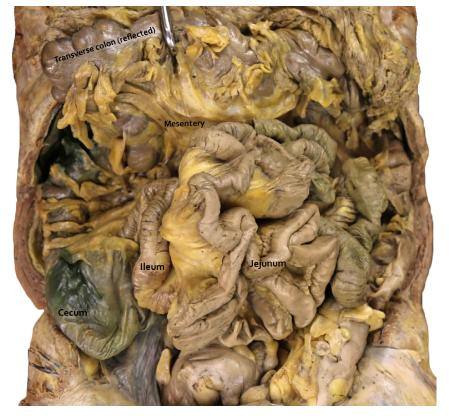

Small Intestine in Situ
(B. Kathleen Alsup & Glenn M. Fox, University of Michigan Medical School, BlueLink)

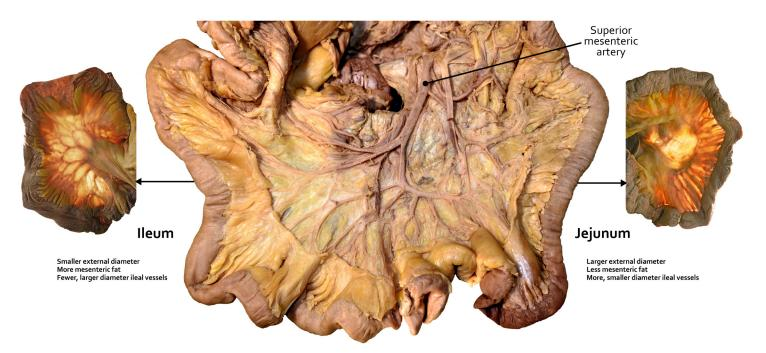

Comparison of ileum and jejunum dissections

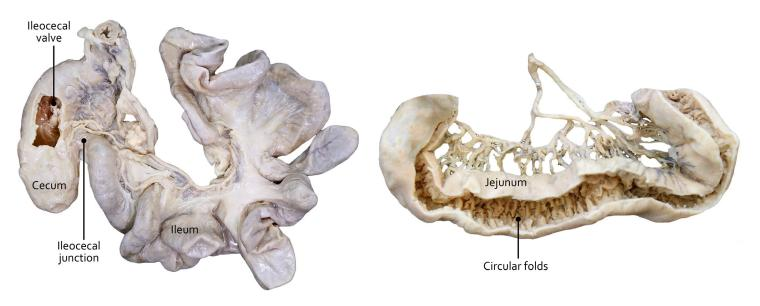

Main features of ileum: thinner wall, no circular folds, many Peyer's patches

Viscera:

Large intestine

Appendix

Ascending, transverse, descending, sigmoid portions of colon

Rectum and anal canal (will be examined with pelvis)

Taeniae coli, haustra coli, epiploic (omental) coli

What is the significance of the left colic flexure with respect to parasympathetic innervation?

Large Intestine in Situ
(B. Kathleen Alsup & Glenn M. Fox, University of Michigan Medical School, BlueLink)

Components of Colon (B. Kathleen Alsup & Glenn M. Fox, University of Michigan Medical School, BlueLink)

Arteries:

Superior mesenteric Inferior mesenteric

Superior mesenteric artery supplies the midgut

Inferior mesenteric artery supplies the hindgut

Veins:

Superior mesenteric Inferior mesenteric Splenic Portal veins to liver

Venous drainage of the midgut and hindgut

Midgut & Hindgut Organs and Vessels

Lab 9

November 8, 2023 - Dr. Doroudi (majid.doroudi@ubc.ca)

Vessels of the Midgut and Hindgut (B. Kathleen Alsup & Glenn M. Fox, University of Michigan Medical School, BlueLink)

Midgut Innervation:

- Superior mesenteric ganglion near root of superior mesenteric artery
- **Sympathetic** nervous system: **T5-T12** (lesser splanchnic nerve)
- Parasympathetic nervous system: vagus nerve
 - Distribution of postganglionic (sympathetic) or preganglionic (parasympathetic) nerve fibers is via arteries
 - **Sympathetics:** inhibitory to gut muscles (and visceral sensory nerves that transmit pain travel with them to enter the spinal cord)
 - Parasympathetics: motor to gut muscles
 - Visceral Sensory: pain fibers travel with sympathetic fibers

Hindgut Innervation:

- Inferior mesenteric ganglion near root of inferior mesenteric artery
- Sympathetic nervous system: L1 & L2
- Parasympathetic nervous system: S2 S4

Questions for the Lab:

- 1) What is the difference between a primary retroperitoneal organ and secondary retroperitoneal organ?

 2) What is the clinical anatomy application of the presence of the Meckel's diverticulum?
- 3) The referred pain arising from the midgut and hindgut organs is felt in which region of the anterior abdominal wall?
- 4) What and where is the McBurney point and what is its clinical application?

LAB 9 DISSECTOR

November 8, 2023 - Dr. Doroudi (majid.doroudi@ubc.ca)

Exploring the Midgut and Hindgut Organs

1. Spread the greater omentum hanging from the greater curvature of the stomach and then reflect it superiorly.

- 2. Find the attachment of the transverse mesocolon to the posterior abdominal wall and from this point try to put the large intestine in the anatomical position. It will frame the small intestine (jejunum and ileum):
 - You should be able to find the cecum, appendix, ascending colon, right colic flexure, transverse colon, left colic flexure, descending colon, sigmoid colon and rectum
- 3. Find one of the colon's taenia coli (ascending, transverse, descending colon) - usually the

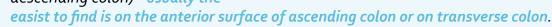

Ileum

External diameter is larger in ileum than jejunal

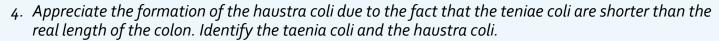

5. Find epiploic (omental) appendices on the surface of the colon (substantial numbers on sigmoid colon).

Superior Mesenteric Artery (SMA)

- 1. Since the mesentery is a double layered peritoneal fold and ALL the branches of SMA are passing between its two layers, we only need to remove one layer of the mesentery in order to expose the arteries.
- 2. Put the small and large intestines in the anatomical position and pull the jejunum and ileum to the left side of the abdominal cavity:
 - You should now be able to see the mesentery of the jejunum and ileum attaching to the posterior abdominal wall
- 3. Remove only one layer of the mesentery close to the beginning of the jejunum and find the stem of the superior mesentery artery (and accompanying vein on its right side).
- 4. During the dissection of SMA, appreciate that there is substantial number of nerve fibers accompanying the arteries, forming the superior mesenteric nerve plexus:
 - You also should be able to find many lymphatic nodules between the two layers of the mesentery (not easy to distinguish from fat)

Note: You do not need to dissect the branches of SMA - we will do it in the midgut / hindgut lab in MEDD 422

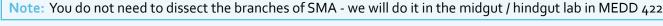

Jejunum

External diameter is larger in ileum than jejunal

LAB 9 DISSECTOR

November 8, 2023 - Dr. Doroudi (majid.doroudi@ubc.ca)

Inferior Mesenteric Artery (IMA)

- 1. Pull the jejunum and ileum loops to the right side of the abdominal cavity and expose the posterior abdominal wall between the mesentery, transverse mesocolon and descending colon.
- 2. Find the stem of IMA behind the parietal peritoneum.
- 3. Like the SMA and its branches, the IMA and its branches are surrounded by substantial number of nerve fibers, forming the inferior mesenteric nerve plexus.

Note: You do not need to dissect the branches of IMA - we will do it in the midgut / hindgut lab in MEDD 422

Portal Vein and its Tributaries

- 1. Trace the **inferior mesenteric vein** on the left side of IMA superiorly to the inferior border of the pancreas.
 - It will drain into the **splenic vein** at this point. (With a high percentage of normal variation, sometimes in drains into the superior mesenteric vein or even directly to the portal vein)
- 2. Follow the **splenic** vein to the right and appreciate that it joins to the superior mesenteric vein behind the neck of pancreas and forms the portal vein.
- 3. Portal vein will move superiorly through the hepatoduodenal ligament and drains into the liver by passing through porta hepatis.

Opening the Midgut and Hindgut Organs

- If the jejunum and ileum as well as the cecum are almost empty, we suggest you to do the next step of the midgut and hindgut dissection.
- 2. Close to the duodenojejunal junction, tie the two ends of a 3cm long of jejunal loop with string.
- Open the wall of the jejunum like a window and clean inside the lumen of the loop by paper towel.

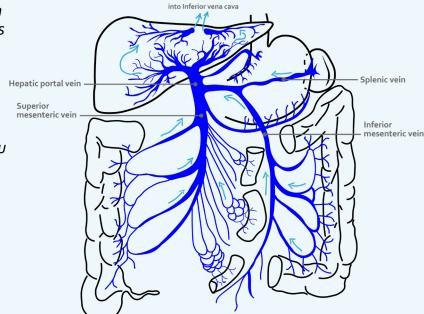

- 4. Do the same procedure for a loop of ileum and compare the mucosal layer of these two regions of the small intestine:
 - You may be able to see the Peyers' patches under the mucous membrane of the ileum
- 5. Ligate (tie) the ascending colon 2cm superior to the ileocecal junction:
 - Open a window at the anterior wall of the cecum at the level of the ileocecal junction. Put the hinge of the window close to the ileocecal junction
- 6. Clean inside the cecum with paper towel and try to find the ileocecal valve.